OPEN ACCESS

Vitiligo, an ancient but still enigmatic disease

Mohamed Badawy Abdel-Naser

Vitiligo is a common acquired depigmentary disorder that is easy to diagnose but difficult to treat. In this disease, functionally epidermal and occasionally hair bulb melanocytes are selectively targeted and lost resulting in milky white patches with or without leukotrichia. The extent and distribution of vitiligo often change during the course of a person's lifetime and its progression is unpredictable. The disease is simply classified into two main types; namely non segmental (generalized) vitiligo, the common symmetrical form, and segmental vitiligo, affecting only one side of the body (Figure 1A). There is sufficient evidence that the two types not only differ in the pathogenesis of melanocyte loss but also in their response to the different treatment modalities. There are three major hypotheses for the pathogenesis of vitiligo that are not exclusive of each other: biochemical/cytotoxic, neural and autoimmune. Genetic predisposition has been also incriminated in the generalized type based on familial findings but genetic studies are inconsistent [1, 2]. Furthermore generalized vitiligo may be associated with several other autoimmune diseases [3, 4]. Available data provide strong evidence supporting an autoimmune pathogenesis of vitiligo in the far more common generalized type [5-7]. As vitiligo can have a major effect on quality of life with stigmatization, avoidance behavior and coping, treatment can be considered and should preferably begin early when the disease is active [8]. Unfortunately, medical treatment is not always successful in repigmenting the viliginous skin and not only patients but also physicians are frequently frustrated with the outcome. In order to alleviate this feeling, it is important

Mohamed Badawy Abdel-Naser

Affiliations: Prof. of Dermatology, Venereology and STDs, Faculty of Medicine, Ain Shams Uni. Cairo, Egypt. Corresponding Author: Mohamed Badawy Abdel-Naser 4 Al Rahman Tower, El Sawah Square Cairo, Egypt, 11281 Ph: 0020-1222342288; Email: abdelnasermb@yahoo.com

Received: 22 May 2015 Published: 02 July 2015 to explain the difficulty of the scientific understanding of the pathogenesis of vitiligo.

Melanin pigment, which is responsible for skin color, is synthesized by the melanocytes which are of neural crest origin that migrate during embryogenesis to reside mainly in the eyes, the epidermis and hair bulbs. However, melanin must be transferred to adjacent keratinocytes by engulfing (phagocytising) terminal melanocyte dendrites with their melanin contents to give the skin its characteristic color. Failure of melanin transfer will result in white depigmented skin. It has been shown that this process of phagocytosis is exerted by basal and viable suprabasal keratinocytes and melanin is carried to outermost layers by the process of keratinocyte division and migration. Migration time of basal keratinocytes with their melanin contents to the outermost layers is 26-42 days; denoting that patients presenting with established depigmented patches must have their melanocytes lost at least several weeks before this time of presentation [9]. This phenomenon makes examining the early changes of the pathogenesis of vitiligo almost impossible and most findings described in literature are rather representing late findings and after melanocyte destruction and cessation of melanin transfer. Accordingly, the most acceptable studies of vitiligo pathogenesis in humans are those obtained from the border between depigmented and pigmented skin (perilesional skin) and while the disease is still active and spreading. These studies consistently revealed the presence of mixed lymphohistiocytic infiltrate, with predominant cytotoxic T lymphocytes in addition to upregulation of several inflammatory cytokines and adhesion molecules, such as IFN γ , TNF α , and ICAM-1 among others. In vitro studies also revealed evidence of an antibody-dependent cellular cytotoxicity; accordingly it is likely that not only cellular but also humoral immunity is involved in the pathogenesis of vitiligo (Figure 2) [5, 10, 11]. The cellular cytotoxicity mechanism has been confirmed in an in vitro skin explants model in which perilesional T cells from vitiligo patients selectively targeted and destructed epidermal melanocytes [6]. Other factors, such as genetic predisposition, oxidative stress, and auto-cytotoxicity may play a role in triggering

EDORIUM Journals

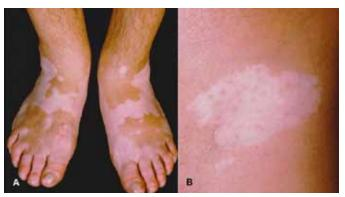

Figure 1: (A) Generalized vitiligo characterized by symmetrical depigmented milky white patches affecting the dorsa of feet, (B) Response to photochemotherapy that appears as perifollicular repigmentation that gradually increases in size to cover the depigmented area.

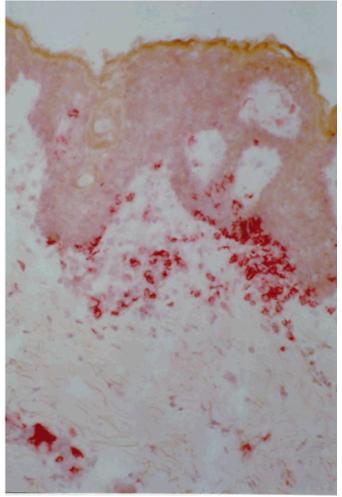

Figure 2: Immunohistochemical finding (Alkaline phophatase antialkaline phosphatase technique) of perilesional skin of vitiligo showing perivascular lymphocytic infiltrate of cytotoxic T lymphocytes (CD8 + T cells) that extends to infiltrate the dermal-epidermal junction and the epidermis (Original magnification x100).

this response. Opponents of the autoimmune mechanism cast doubt on it due to the paucity of the infiltrate and the difficulty of demonstrating the anti-melanocyte antibodies. However, they are overlooking two important facts namely, that all in vivo studies revealed late findings as already explained and several weeks after completion of melanocyte destruction and hence down regulation of the auto immunological reactions. The second fact is the fastidious nature of melanocytes as shown in vivo by their easy destruction by cryotherapy, burns and chemicals (substituted phenols) and in vitro by the difficulty of their selective cultivation requiring several melanocyte mitogens and limited life span [12].

In the light of these inherent difficulties in fully understanding the pathogenesis of melanocyte damage and loss in vitiligo, current treatment modalities are directed towards stopping progression of the disease and achieving repigmentation. Corticosteroids (systemic and topically) and other topical immunomodulators are helpful in cases of active vitiligo and vitiligo of recent onset and before complete destruction of melanocytes. The mechanism of action is to inhibit the autoimmune/ inflammatory reaction. Photo(chemo)therapy (such as topical/systemic PUVA, narrow band UVB and excimer laser) is instead of are effective in early and active cases and also in well established cases [13-16]. The mechanism of action is not only to inhibit the autoimmune reaction but also to mainly stimulate division and migration of hair bulb melanocytes and melanocytes from the adjacent pigmented skin; unfortunately division of melanocytes is limited and their migration is inherently slow (Figure 1B). Medical treatments therefore require several months or vears in order to achieve favorable results and this delayed and slow repigmentation response is an additional reason for patient and physician frustration. Furthermore acral lesions and lesions over boney prominences are known to be resistant to all medical treatments as they lack hairs which are the main source of replicating and migrating replenishing melanocytes. To circumvent these limitations, surgery, such as split thickness skin grafts, minigrafting, suction blister grafting and non-cultured and cultured melanocytes can be applied to difficult to treat areas in stable vitiligo cases and after failure of adequate medical treatment [17-19]. In general, surgical treatment, which is practically a melanocyte transfer, is suitable for localized lesions of generalized vitiligo and cases of segmental vitiligo which is known to be less responsive to medical therapy. The choice of the procedure depends on physician's comfort and experience (Figures 3, 4). Combination of medical and surgical treatments is usually advisable as it may improve the surgical outcome. A further concern is the criteria of stable vitiligo which is one of the prerequisites of the success of surgery; so far there is no general consensus about them and loss of the transplanted melanocytes may occur, i.e., Koebner phenomenon [20, 21]. It is at this point that the frustration reaches its maximum and patients lose hope of cure and they are not willing to try any further treatments. Cosmetic options provide ultimate help and include makeup, a self-tanner and skin dye [22]. In cases of widespread vitiligo usually involving large areas (>80%

EDORIUM Journals

Edorium J Dermatol 2015;1:1–4. www.edoriumjournalofdermatology.com

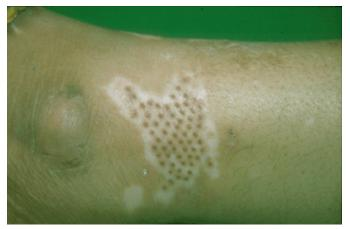

Figure 3: Repigmentation following minigrafting showing diffuse repigmentation around the grafts. Although cobble stoning is frequent, it is still acceptable for the patient as it is regarded as a natural color.

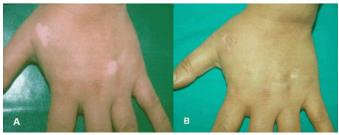

Figure 4: (A) generalized vitiligo showing few localized lesions of the dorsa of the hands, (B) Following the suction blister procedure there is a uniform color covering almost all the depigmented lesions. The small uncovered depigmented areas respond well to photochemotherapy.

of the entire integument) depigmentation of normally pigmented skin seems plausible [23].

In conclusion, the frustration of patients and physicians alike from vitiligo pathogenesis and hence treatment is understandable and expected, nevertheless further research of this disorder and the advances of cell and tissue culture techniques will greatly and continuously improve our understanding and treatment of this enigmatic ancient disease.

How to cite this article

Abdel-Naser MB. Vitiligo, an ancient but still enigmatic disease. Edorium J Dermatol 2015;1:1–4.

Article ID: 100001D02MA2015

doi:10.5348/D02-2015-1-ED-1

Author Contributions

Mohamed Badawy Abdel-Naser – Substantial contributions to conception and design, Acquisition of data, Analysis and interpretation of data, Drafting the article, Revising it critically for important intellectual content, Final approval of the version to be published

Guarantor

The corresponding author is the guarantor of submission.

Conflict of Interest

Authors declare no conflict of interest.

Copyright

© 2015 Mohamed Badawy Abdel-Naser et al. This article is distributed under the terms of Creative Commons Attribution License which permits unrestricted use, distribution and reproduction in any medium provided the original author(s) and original publisher are properly credited. Please see the copyright policy on the journal website for more information.

REFERENCES

- 1. Whitton ME, Pinart M, Batchelor J, et al. Interventions for vitiligo. Cochrane Database Syst Rev 2015 Feb 24;2:CD003263.
- 2. Boissy RE, Nordlund JJ. Vitiligo: current medical and scientific understanding. G Ital Dermatol Venereol 2011 Feb;146(1):69–75.
- 3. Lotti T, D'Erme AM. Vitiligo as a systemic disease. Clin Dermatol 2014 May-Jun;32(3):430–4.
- 4. Ingordo V, Cazzaniga S, Raone B, et al. Circulating autoantibodies and autoimmune comorbidities in vitiligo patients: a multicenter Italian study. Dermatology 2014;228(3):240–9.
- 5. Abdel-Naser MB, Krüger-Krasagakes S, Krasagakis K, Gollnick H, Abdel-Fattah A, Orfanos CE. Further evidence for involvement of both cell mediated and humoral immunity in generalized vitiligo. go.Pigment Cell Res 1994 Feb;7(1):1–8.
- 6. van den Boorn JG, Konijnenberg D, Dellemijn TA. et al. Autoimmune destruction of skin melanocytes by perilesional T cells from vitiligo patients. J Invest Dermatol 2009 Sep;129(9):2220–32.
- Dwivedi M, Kemp EH, Laddha NC, Mansuri MS, Weetman AP, Begum R. Regulatory T cells in vitiligo: Implications for pathogenesis and therapeutics. Autoimmun Rev 2015 Jan;14(1):49–56.
- 8. Krüger C, Schallreuter KU. Stigmatisation, Avoidance Behaviour and Difficulties in Coping are Common Among Adult Patients with Vitiligo. Acta Derm Venereol 2015 Apr 28;95(5):553–8.

- Halprin KM. Epidermal "turnover time"--a reexamination. Br J Dermatol 1972 Jan;86(1):14– 9.
- 10. Richmond JM, Frisoli ML, Harris JE. Innate immune mechanisms in vitiligo: danger from within. Curr Opin Immunol 2013 Dec; 25(6):676– 82.
- 11. Chatterjee S, Eby JM, Al-Khami AA, A quantitative increase in regulatory T cells controls development of vitiligo. J Invest Dermatol 2014 May;134(5):1285–94.
- 12. Abdel-Naser MB. Mitogen requirements of normal epidermal human melanocytes in a serum and tumor promoter free medium. Eur J Dermatol 2003 Jan-Feb;13(1):29–33.
- 13. Pacifico A, Leone G. Photo(chemo)therapy for vitiligo. Photodermatol Photoimmunol Photomed 2011 Oct;27(5):261–77.
- 14. Xiao BH, Wu Y, Sun Y, Chen HD, Gao XH. Treatment of vitiligo with NB-UVB: A systematic review. J Dermatolog Treat 2014 Aug 26:1–7.
- 15. Sun Y, Wu Y, Xiao B, et al. Treatment of 308nm excimer laser on vitiligo: A systemic review of randomized controlled trials. J Dermatolog Treat 2015 Jan 30:1–7.
- Zhang Y, Mooneyan-Ramchurn JS, Zuo N, Feng Y, Xiao S. Vitiligo nonsurgical treatment: a review of latest treatment researches. Dermatol Ther 2014 Sep-Oct;27(5):298–303.

- 17. Falabella R. Grafting and transplantation of melanocytes for repigmenting vitiligo and other types of leukoderma. Int J Dermatol 1989 Jul-Aug;28(6):363–9.
- Wassef C, Lombardi A, Khokher S, Rao BK. Vitiligo surgical, laser, and alternative therapies: a review and case series. J Drugs Dermatol 2013 Jun 1;12(6):685–91.
- 19. Mulekar SV, Isedeh P. Surgical interventions for vitiligo: an evidence-based review. Br J Dermatol 2013 Oct;169 Suppl 3:57–66.
- 20. Sahni K, Parsad D. Stability in Vitiligo: Is there a Perfect Way to Predict it? J Cutan Aesthet Surg 2013 Apr;6(2):75–82.
- 21. Rao A, Gupta S, Dinda AK, et al. Study of clinical, biochemical and immunological factors determining stability of disease in patients with generalized vitiligo undergoing melanocyte transplantation. Br J Dermatol 2012 Jun;166(6):1230–6.
- 22. Levy LL, Emer JJ. Emotional benefit of cosmetic camouflage in the treatment of facial skin conditions: personal experience and review. Clin Cosmet Investig Dermatol 2012;5:173–82.
- 23. Tan ES, Sarkany R. Topical monobenzyl ether of hydroquinone is an effective and safe treatment for depigmentation of extensive vitiligo in the medium term: a retrospective cohort study of 53 cases. Br J Dermatol 2015 Jun;172(6):1662–4.

